

AD _____

COOPERATIVE AGREEMENT DAMD17-94-V-4012

TITLE: PET-FDG Imaging in Metastatic Breast Cancer Treated with
High Dose Chemotherapy and Stem Cell Support

PRINCIPAL INVESTIGATOR: Abass Alavi, M.D.

CONTRACTING ORGANIZATION: University of Pennsylvania
Philadelphia, Pennsylvania 19104-4283

REPORT DATE: September 1996

TYPE OF REPORT: Annual

PREPARED FOR: U.S. Army Medical Research and Materiel Command
Fort Detrick, Maryland 21702-5012

DISTRIBUTION STATEMENT: Approved for public release;
distribution unlimited

The views, opinions and/or findings contained in this report are those of the author(s) and should not be construed as an official Department of the Army position, policy or decision unless so designated by other documentation.

DTIC QUALITY INSPECTED 1

REPORT DOCUMENTATION PAGE

Form Approved
OMB No. 0704-0188

Public reporting burden for this collection of information is estimated to average 1 hour per response, including the time for reviewing instructions, searching existing data sources, gathering and maintaining the data needed, and completing and reviewing the collection of information. Send comments regarding this burden estimate or any other aspect of this collection of information, including suggestions for reducing this burden, to Washington Headquarters Services, Directorate for Information Operations and Reports, 1215 Jefferson Davis Highway, Suite 1204, Arlington, VA 22202-4302, and to the Office of Management and Budget, Paperwork Reduction Project (0704-0188), Washington, DC 20503.

1. AGENCY USE ONLY (Leave blank)		2. REPORT DATE September 1996	3. REPORT TYPE AND DATES COVERED Annual (1 Sep 95 - 31 Aug 96)	
4. TITLE AND SUBTITLE PET-FDG Imaging in Metastatic Breast Cancer Treated with High Dose Chemotherapy and Stem Cell Support			5. FUNDING NUMBERS DAMD17-94-V-4012	
6. AUTHOR(S) Abass Alavi, M.D.				
7. PERFORMING ORGANIZATION NAME(S) AND ADDRESS(ES) University of Pennsylvania Philadelphia, Pennsylvania 19104-3246			8. PERFORMING ORGANIZATION REPORT NUMBER	
9. SPONSORING/MONITORING AGENCY NAME(S) AND ADDRESS(ES) U.S. Army Medical Research and Materiel Command Fort Detrick Frederick, Maryland 21702-5012			10. SPONSORING/MONITORING AGENCY REPORT NUMBER	
11. SUPPLEMENTARY NOTES			19970113 048	
12a. DISTRIBUTION / AVAILABILITY STATEMENT Approved for public release; distribution unlimited			12b. DISTRIBUTION CODE	
13. ABSTRACT (Maximum 200) This study is designed to assess the effectiveness of positron emission tomography (PET) with fluorodeoxyglucose in patients with metastatic breast cancer undergoing high dose chemotherapy with stem cell rescue. It includes patients enrolled on two high dose chemotherapy trials (PBT-1 and UPCC # 3195). So far, 24 patients have been enrolled in the protocol, and the study is proceeding as planned. We have performed a preliminary analysis of the PET studies of 17 patients performed before high dose chemotherapy. In this subgroup of patients, 11 had active disease demonstrated on the PET study, and 6 had no evidence of metabolically active disease. Three subjects had disease involvement demonstrated only on PET imaging, and in one case, PET confirmed the clinical impression of responding liver metastases shown on CT. Several repeat studies have been performed and will be analyzed when enough prognostic information becomes available. Patient accrual is ongoing and the study is proceeding as scheduled. PET FDG imaging is a promising tool that can potentially predict early therapeutic failure.				
14. SUBJECT TERMS Breast Cancer, Positron emission tomography, Bone marrow transplantation			15. NUMBER OF PAGES 14	
			16. PRICE CODE	
17. SECURITY CLASSIFICATION OF REPORT Unclassified	18. SECURITY CLASSIFICATION OF THIS PAGE Unclassified	19. SECURITY CLASSIFICATION OF ABSTRACT Unclassified	20. LIMITATION OF ABSTRACT Unlimited	

FOREWORD

Opinions, interpretations, conclusions and recommendations are those of the author and are not necessarily endorsed by the US Army.

Where copyrighted material is quoted, permission has been obtained to use such material.

Where material from documents designated for limited distribution is quoted, permission has been obtained to use the material.

Citations of commercial organizations and trade names in this report do not constitute an official Department of Army endorsement or approval of the products or services of these organizations.

In conducting research using animals, the investigator(s) adhered to the "Guide for the Care and Use of Laboratory Animals," prepared by the Committee on Care and Use of Laboratory Animals of the Institute of Laboratory Resources, National Research Council (NIH Publication No. 86-23, Revised 1985).

✓ For the protection of human subjects, the investigator(s) adhered to policies of applicable Federal Law 45 CFR 46.

In conducting research utilizing recombinant DNA technology, the investigator(s) adhered to current guidelines promulgated by the National Institutes of Health.

In the conduct of research utilizing recombinant DNA, the investigator(s) adhered to the NIH Guidelines for Research Involving Recombinant DNA Molecules.

✓ In the conduct of research involving hazardous organisms, the investigator(s) adhered to the CDC-NIH Guide for Biosafety in Microbiological and Biomedical Laboratories.

Shaw Aky MD 9/23/56
PI - Signature Date

TABLE OF CONTENTS

INTRODUCTION	5
BODY	6
Materials and Methods.....	6
Patient Selection.....	6
Chemotherapy Studies.....	7
PET Camera	7
Whole body scanning technique.....	8
Qualitative interpretation.....	8
Quantification.....	8
Results.....	9
Qualitative interpretation.....	9
Conclusion.....	10
References	10
Figure 1	12
Table 1.....	13
Table 2.....	14

INTRODUCTION

Positron emission tomography (PET) was introduced as a research modality to investigate physiological and biochemical alterations in the brain and heart¹. Many radiopharmaceuticals have been introduced for the study of various organs, but ¹⁸F-fluoro-2-deoxy-2-glucose (FDG) is generally considered the most useful radiopharmaceutical for the diagnosis of various tumors. Breast cancers have enhanced glycolytic activity and have a significant overexpression of glucose transporters². Tumor hypoxia has been shown to increase FDG retention³, and the tracer has been shown to be mainly incorporated in malignant cells⁴.

There are now several reports of studies of patients with breast cancer, suggesting that the PET-FDG technique is effective in diagnosing and following patients with primary and metastatic breast tumors⁵⁻¹⁰. A recent retrospective study on the efficacy of PET in detecting axillary lymph node involvement has suggested potential cost savings by reducing the number of axillary dissections for breast cancer. Almost 74,000 women (75% patients) with primary breast tumors could potentially be spared axillary dissection based on the sensitivity and specificity of PET-FDG imaging to detect lymph node involvement¹¹.

Some groups have reported on the use of PET to evaluate tumor response to therapy. Wahl¹² described the use of PET-FDG for monitoring the treatment response of primary breast cancer. Eleven patients with large primary cancers were studied before chemohormonotherapy and at four times after initiating treatment (at days 8, 21, 42 and 63). The quantitative PET scans showed a rapid decrease in tumor glucose metabolism in all eight patients whose cancers responded clinically, but no change in the 3 non responding patients. Qualitative (visual) analysis gave the same result. The metabolic change preceded clinical evidence of response (mammographic change), and in some patients the mammogram was difficult to interpret due to dense breast tissue. Thus, the PET-FDG appeared to be an early and accurate predictor of breast cancer response. Huovinen et al¹³, using ¹¹C-Methionine, reported changes in uptake in soft tissue lesions of eight patients treated with chemotherapy, hormone therapy or radiation. The PET responses correlated with clinical responses; uptake increased in those who showed progressive disease, and decreased in patients with stable or improving lesions. Jansson et al¹⁴ studied sixteen patients with locally advanced and metastatic breast cancers receiving chemotherapy. They noted a decrease in uptake (¹¹C-Methionine or FDG) compared to pretreatment scans in eight of twelve responders after the first course of therapy (scans were performed at 6 - 13 days after treatment). Scans done after a third chemotherapy course showed a decrease in all clinical responders. These responses were noted in breast, axillary nodes, pleura and liver.

The purpose of our study is to evaluate the effectiveness of PET-FDG in patients with metastatic breast cancer who are also being treated with high dose chemotherapy and stem cell rescue. The hypotheses of the study are as follow:

- 1) Active tumor sites shown by anatomical imaging methods will be associated with high levels of metabolic activity while inactive sites will be reflected by low levels of FDG uptake.
- 2) Reduction in tumor metabolic activity of tumors will be an early predictor of response to high dose chemotherapy.
- 3) Patients with no abnormal FDG uptake prior to high dose chemotherapy will live longer than patients with tumor that are metabolically active.

The use of PET in this setting is potentially cost-saving considering the high costs of stem cell rescue. Non responders do not need to undergo further chemotherapy with consequent suffering and high costs, when palliation is more appropriate. On the other hand, the ability to predict the response to chemotherapy in responders might enable the physician to modulate the treatment for each patient.

The study includes a homogeneous group of patients entered on two University of Pennsylvania studies for the treatment of breast cancer with high dose chemotherapy. The chemotherapy protocols are protocol UPCC #3195 and Protocol PBT-1.

BODY

Materials and Methods

Patient Selection:

Patients selected for entry in this study are women accepted for one of the two high dose chemotherapy protocols utilizing autologous stem cell support at the University of Pennsylvania. The two protocols are: Protocol UPCC #3195 ("Phase II Pilot Study of High Dose Chemotherapy With Melphalan Followed by Cyclophosphamide, Thiotepa, and Carboplatin with Cyclophosphamide and G-CSF Augmented Peripheral Stem Cell Support For Women With Responding Metastatic Breast Cancer") or Protocol PBT-1 ("Phase III Randomized Comparison of Maintenance Chemotherapy with Cyclophosphamide, Methotrexate and 5-FU vs. High Dose Chemotherapy with Cyclophosphamide, Thiotepa and Carboplatin and autologous bone marrow support for women with metastatic breast cancer who are responding to conventional induction chemotherapy").

Chemotherapy Studies:

UPCC #3195: This study is a University of Pennsylvania Cancer Center single institutional trial designed for patients with metastatic disease or inflammatory breast cancer. Those patients with no evaluable disease or a documented complete or partial response to standard chemotherapy are treated with high dose sequential chemotherapy and peripheral stem cell rescue. Patients receive high dose Cyclophosphamide followed by G-CSF to stimulate stem cell production. This is followed by apheresis to harvest stem cells. When blood count recovery has occurred, high dose Melphalan is administered to the patient followed by infusion of one-third of the collected stem cells. Twenty-one days later, the patient is treated with high dose chemotherapy regimen consisting of Cyclophosphamide (1500 mg/m^2), Thiotepa (125 mg/m^2) and Carboplatin (200 mg/m^2), each drug being given daily for four days. This is followed by peripheral stem cell reinfusion.

PBT-1: The purpose of this study is to compare the time to treatment failure, overall survival and toxicity in patients with metastatic breast cancer who are treated with conventional chemotherapy alone or conventional dose chemotherapy followed by high dose chemotherapy and autologous bone marrow rescue. Patients are entered in this trial prior to receiving any chemotherapy for metastatic disease. They will then receive Cytoxan, Adriamycin and 5-FU. At the end of 4 - 6 cycles of treatment for metastatic disease, the patients will be reevaluated. Those in a partial response or in a complete response will then be randomized either to continue the same chemotherapy (or change from Adriamycin to Methotrexate after a total dose of Adriamycin has been given) until relapse or to receive high dose therapy and autologous bone marrow treatment with no further therapy after the transplant. The high dose regimen consists of 4 days of Cyclophosphamide (1500 mg/m^2), Thiotepa (125 mg/m^2) and Carboplatin (200 mg/m^2). The patients who undergo bone marrow transplantation are selected for this PET study.

PET Camera:

The PENN PET 240H camera, manufactured by UGM, has been used extensively over the last 5 years for FDG and ^{15}O -water brain studies, FDG whole-body cancer studies, and FDG/ ^{13}N -ammonia cardiac studies. This scanner is based on NaI(Tl) position-sensitive detectors, which leads to high spatial resolution, 5.5 mm (FWHM) in the transverse and axial directions, and fine spatial sampling, 2 mm in both the transverse and axial directions¹⁵. The fine axial sampling, in particular, is a unique advantage of the system, leading to a maximum of 64 slices, which helps us achieve accurate quantification and reduce the partial volume effect in PET¹⁶. To achieve the maximum sensitivity, the scanner operates as a full-time 3D system, without septa.

Whole body scanning technique:

The whole-body scanning is carried out according to the ongoing protocol in our laboratory. Currently, 114 $\mu\text{Ci/kg}$ is injected intravenously in the patient. Forty minutes later, the patient is positioned supine in the scanner, feet first, with her arms extended and folded behind the neck. The scanner is then moved by successive 6 cm steps to image the desired areas. This position allows imaging the entire supraclavicular and axillary lymph node sites. A post-emission transmission scan is then obtained. The scanning area includes the entire chest and supraclavicular regions.

Image Reconstruction techniques:

All the tomographic images are reconstructed with filtered back projection with a Hanning filter for a final image resolution of approximately 6 mm. We also reconstructed all studies with a new iterative reconstruction algorithm, the ordered subset expectation maximization algorithm^{17, 18}, to further improve image quality for qualitative and quantitative interpretation.

Qualitative interpretation:

The images are read by two experienced observers on the whole body images, without attenuation or scatter correction. The readers are blinded to clinical and other radiological information. Regions of the body were considered abnormal according to the following criteria: nodal disease was identified when a clearly defined nodular abnormality could be demonstrated in lymph node groups, exceeding regional average activity; local bone involvement was considered for areas with focally increased tracer uptake higher than maximal marrow activity; diffuse bone marrow involvement was considered if the tracer retention exceeded that of liver activity; liver and other soft tissue lesions were considered positive if clear nodular areas of increased tracer retention were identified, exceeding regional average activity. Increased areas of tracer retention corresponding to sites of normal physiologic distribution (urinary tract, bowels, muscle groups, heart, thyroid, etc.) were not considered abnormal.

Quantification

Quantitative analysis will be carried out on attenuation and scatter corrected images by assigning regions of interest (ROI) over the area(s) of abnormal uptake visually determined. One quantitative measure of the uptake of a given isotope in a tumor is the standardized uptake value (SUV)¹⁹ which is defined as:

$$\text{SUV} = (\text{uptake activity/gram of tissue})/(\text{injected activity/gram of patient weight}).$$

In malignant tumors, $\text{SUV} > 2$, sometimes reaching as high as 9-10, whereas in normal tissue $\text{SUV} \approx 1$. Two types of measurements will be made with this analysis. One will consist of

drawing a ROI which will include the entire area of abnormal uptake from which an average SUV for the abnormality will be calculated. The other will consist of sampling the most active portion of the lesion to determine the maximum activity concentration in the tumor. While the former will be used to measure the overall tumor activity, the latter will be considered for grading the tumor.

Results:

Twenty-four patients have now completed their initial PET study, and some have completely or partially completed their post-treatment studies. The subject characteristics and the PET studies completed to date are reported in table 1. Due to the nature of the disease, it has not been always possible to obtain the repeat studies exactly on schedule, but every attempt has been made to obtain them in a reasonable way to accommodate patient availability and preserve the scientific integrity of the project. Some repeat studies have been delayed due to patient illness, or occasionally due to the long distances needed to travel to our medical center. Two patients have died from their disease ($n = 1$) or from complications of their treatment ($n = 1$), one subject has moved to another location and will not be available for further PET studies, and one patient has refused to undergo further PET studies after the initial one. Patient accrual is proceeding on schedule and as planned.

Since these patients are currently under protocol, we are accumulating data concerning clinical evaluation, biochemical tests, and correlative imaging methods. These will be analyzed when all PET studies will have been completed.

We have also implemented an iterative reconstruction algorithm (ordered subsets expectation maximization algorithm) to improve the image quality of whole-body studies and reduce artifacts produced by non uniform distribution of activity, especially in the thorax and the pelvis²⁰. In our analysis of this algorithm, we have clearly shown significant improvement in image quality, with reduction of the noise content of the reconstructed images (figure 1). Combined with improvements in our techniques of attenuation correction²¹, we are able to achieve optimal quantitative whole-body studies for this protocol. These improvements are applied on all studies acquired for this protocol.

Qualitative interpretation:

Until now, 24 patients have had their initial PET studies before entering their high dose chemotherapy protocol. We have so far analyzed the results of the initial PET examinations in 17 of these patients to assess the prevalence of disease in metastatic breast cancer patients before high dose chemotherapy with stem cell rescue. The results of the PET studies were compared with the results of clinical examination and other radiological data, and are reported in table 2. In this

subgroup of patients, 11 had active disease demonstrated on the PET study, and 6 had no evidence of metabolically active disease. Three subjects had disease involvement demonstrated only on PET imaging, and one subject had evidence of small (< 1 cm) liver lesion on CT that were not shown on PET imaging. Interestingly, this subject had had substantial reduction ($>75\%$) in the size of the liver lesions due to previous chemotherapy, and it is probable that the PET study represents a true negative in that case. Thus, PET FDG imaging agreed with the clinical and other imaging data in 13/17 patients (76%), demonstrated unsuspected active disease in 3/17 patients (18%), and concurred with the clinical impression of responding liver metastases in the remaining subject.

In order to be blinded to the clinical data, the final comparisons between the qualitative and quantitative PET interpretations with clinical and other radiological data will only be done at the end of the study. We are also studying normal variants from whole body PET studies performed in other research protocols unrelated to cancer applications. This will allow us to refine our quantitative and qualitative criteria for confirmation or exclusion of the presence of disease.

Conclusion:

Our project is successfully underway, and patient accrual is proceeding as planned. The initial data analysis appears promising. We are demonstrating that FDG PET imaging provides unique independent information about disease activity in patients with breast cancer prior to high dose chemotherapy. The role of FDG PET in establishing prognosis and in assessing the outcome of treatment is being actively studied. Further subject accrual is underway and no significant difficulties are expected to be encountered for successful completion of the project. We believe the results of this study will be of considerable importance in the management of patients with breast cancer who are being considered for bone marrow transplantation.

References:

1. Reivich M, Alavi A. Positron emission tomography. New York: Alan R. Liss, Inc., 1985:478.
2. Brown RS, Wahl RL. Overexpression of Glut-1 glucose transporter in human breast cancer. An immunohistochemical study. *Cancer* 1993; 72:2979-85.
3. Clavo AC, Brown RS, Wahl RL. Fluorodeoxyglucose uptake in human cancer cell lines is increased by hypoxia. *Journal of Nuclear Medicine* 1995; 36:1625-32.
4. Brown RS, Leung JY, Fisher SJ, Frey KA, Ethier SP, Wahl RL. Intratumoral distribution of tritiated fluorodeoxyglucose in breast carcinoma: I. Are inflammatory cells important? *Journal of Nuclear Medicine* 1995; 36:1854-61.
5. Adler LP, Crowe JP, al-Kaisi NK, Sunshine JL. Evaluation of breast masses and axillary lymph nodes with [F-18] 2-deoxy-2-fluoro-D-glucose PET. *Radiology* 1993; 187:743-50.
6. Minn H, Soini I. [18F]fluorodeoxyglucose scintigraphy in diagnosis and follow up of treatment in advanced breast cancer. *Eur J Nucl Med* 1989; 15:61-6.

7. Nieweg OE, Wong WH, Singletary SE, Hortobagyi GN, Kim EE. Positron emission tomography of glucose metabolism in breast cancer. Potential for tumor detection, staging, and evaluation of chemotherapy. *Ann N Y Acad Sci* 1993; 698:423-8.
8. Nieweg OE, Kim EE, Wong WH, et al. Positron emission tomography with fluorine-18-deoxyglucose in the detection and staging of breast cancer. *Cancer* 1993; 71:3920-5.
9. Wahl RL, Cody RL, Hutchins GD, Mudgett EE. Primary and metastatic breast carcinoma: initial clinical evaluation with PET with the radiolabeled glucose analogue 2-[F-18]-fluoro-2-deoxy-D-glucose. *Radiology* 1991; 179:765-70.
10. Crowe JP, Jr., Adler LP, Shenk RR, Sunshine J. Positron emission tomography and breast masses: comparison with clinical, mammographic, and pathological findings. *Ann Surg Oncol* 1994; 1:132-40.
11. Adler L, Cascade E, Crowe J, et al. Clinical application and economic implications of PET in the assessment of axillary lymph node involvement in breast cancer: a retrospective study. Abstract from the 1994 ICP meeting. Fairfax: Institute for Clinical PET, 1994.
12. Wahl RL, Zasadny K, Helvie M, Hutchins GD, Weber B, Cody R. Metabolic monitoring of breast cancer chemohormonotherapy using positron emission tomography: initial evaluation. *J Clin Oncol* 1993; 11:2101-11.
13. Huovinen R, Leskinen-Kallio S, Nagren K, Lehtikainen P, Ruotsalainen U, Teras M. Carbon-11-methionine and PET in evaluation of treatment response of breast cancer. *Br J Cancer* 1993; 67:787-91.
14. Jansson T, Westlin JE, Ahlstrom H, Lilja A, Langstrom B, Bergh J. Positron emission tomography studies in patients with locally advanced and/or metastatic breast cancer: a method for early therapy evaluation? *J Clin Oncol* 1995; 13:1470-7.
15. Karp JS, Muehllehner G. Standards for performance measurements of PET scanners: evaluation with the UGM PENN-PET 240H scanner. *Med Prog Technol* 1991; 17:173-87.
16. Karp JS, Daube-Witherspoon ME, Muehllehner G. Factors affecting accuracy and precision in PET volume imaging. *J Cereb Blood Flow Metab* 1991; 11:A38-44.
17. Hudson H, Larkin R. Accelerated image reconstruction using ordered subsets of projection data. *IEEE Trans Med Imag* 1994; MI-1:113-122.
18. Meikle S, Hutton B, Bailey D, Hooper P, Fulham M. Accelerated EM reconstruction in total-body PET: potential for improving tumor detectability. *Phys Med Biol* 1994; 39:1689-1709.
19. Zasadny KR, Wahl RL. Standardized uptake values of normal tissues at PET with 2-[fluorine-18]-fluoro-2-deoxy-D-glucose: variations with body weight and a method for correction. *Radiology* 1993; 189:847-50.
20. Benard F, Smith R, Karp J, Ozdemir S, Alavi A. Improved image quality of whole-body FDG-PET scans by employing a practical algorithm: expectation maximization with ordered subsets (EM-OS). *J Nucl Med* 1996; 37:130P.
21. Smith R, Benard F, Alavi A, Karp J. An optimized protocol for attenuation corrected, whole-body FDG-PET images of cancer patients (Abstract). *Eur J Nucl Med* 1996; 23:1123.

FIGURE 1

A. Filtered backprojection reconstruction



B. Ordered Subsets Expectation Maximization



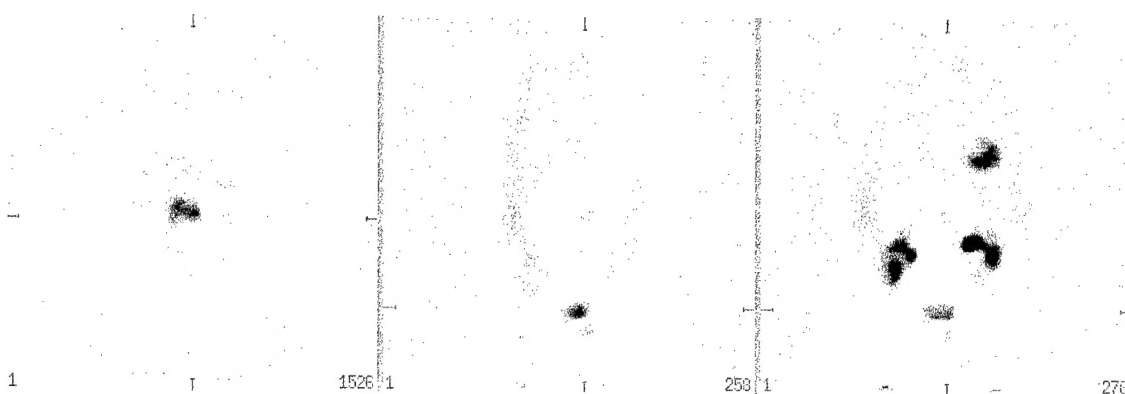

PET FDG study of a woman with metastatic breast cancer. This study is a repeat PET scan after high dose chemotherapy and bone marrow transplantation, showing the persistence of several metabolically active metastatic tumor sites. Compared with the initial PET study (not shown), there has been progression of the extent of disease. Unfortunately, little benefits have been gained from the high dose chemotherapy in this case.

This case also illustrates progress we made with image reconstruction techniques. The images reconstructed with standard filtered backprojection (panel A, above) are much noisier than those reconstructed with our most recent techniques (panel B). The slices are 4 mm thick.

TABLE 1

Initials	AGE	Baseline	2nd Study	3rd Study
J.D.	46	x		
J.S.	44	x		
B.K.	56	x		
C.G.	53	x		
J.G.	52	x		
A.W.	49	x	x	x
C.G.	47	x	x	
R.G.	54	x		
P.M.	26	x	x	
P.M.	48	x	x	
K.S.	36	x	x	
A.T.	45	x		
J.H.	46	x	x	
J.M.	39	x	x	
A.M.	61	x		
S.D.	42	x	x	
I.S.	46	x		
D.B.	47	x		
J.S.	43	x	x	
N.T.	43	x		
B.W.	37	x		
J.M.	36	x		
C.P.	56	x		
K.F.	47	x		

Median Age:	44
-------------	----

PET studies completed to date in patients with metastatic breast cancer undergoing high dose chemotherapy with stem cell support. The baseline study is obtained before treatment, while the repeat studies are obtained after high dose chemotherapy with stem cell rescue.

TABLE 2

A. Distribution of initial metastatic sites diagnosed before conventional chemotherapy

Sites of tumor involvement	Number of patients
Local recurrence	11/17
Lymph nodes	9/17
Bone or bone marrow	10/17
Other visceral organs	11/17

B. Initial comparison of PET and clinical and other imaging data in a subset of 17 patients before high dose chemotherapy

PET results	Clin. and Radiol. results		
	Tumor	No tumor	Total
Active	8	3	11
Inactive	1*	5	6
Total	9	8	17

*Responding liver with a tumor size reduction > 75%